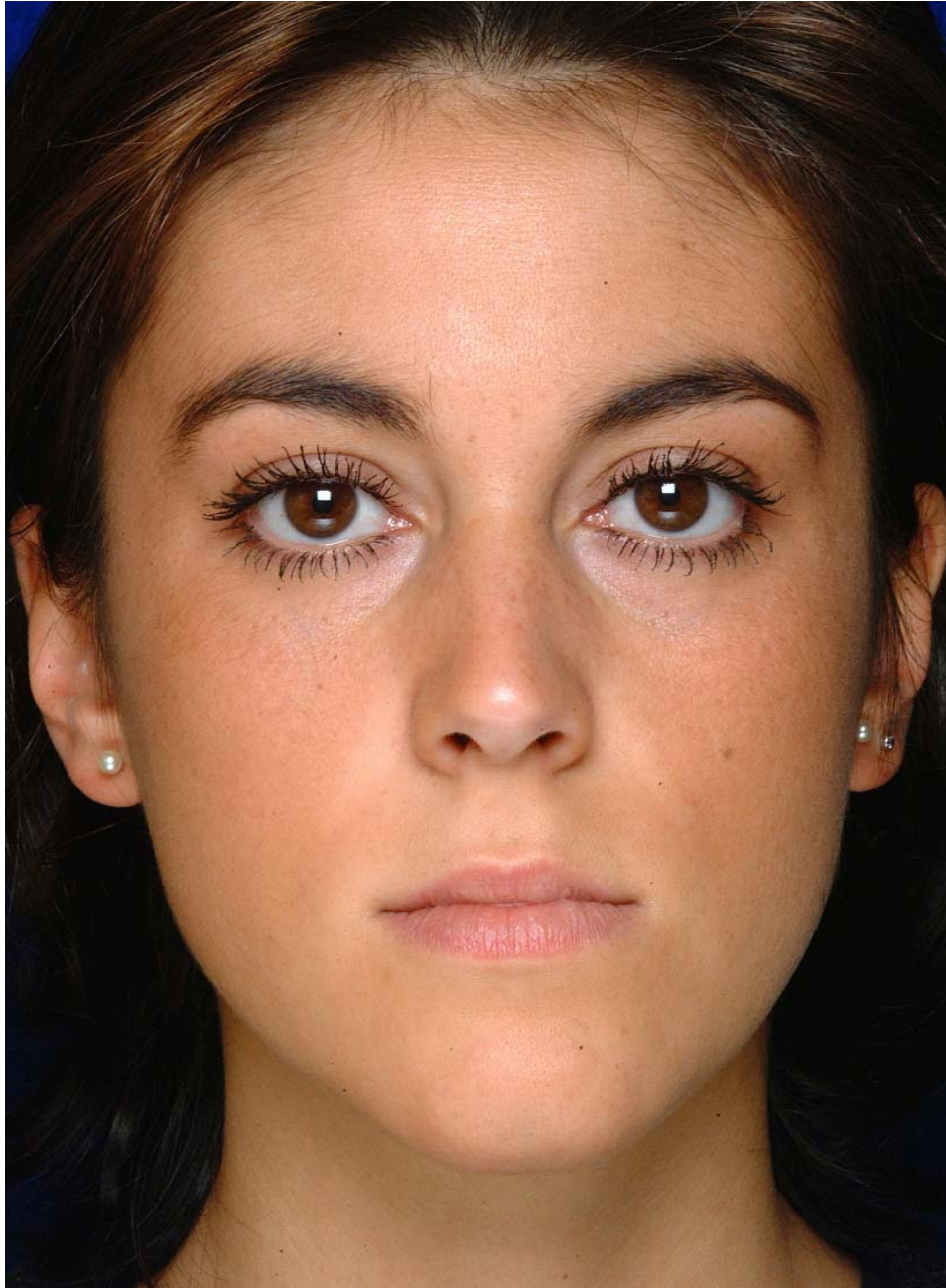
Clinical case n° 6
Fig. 6-01 frontal view



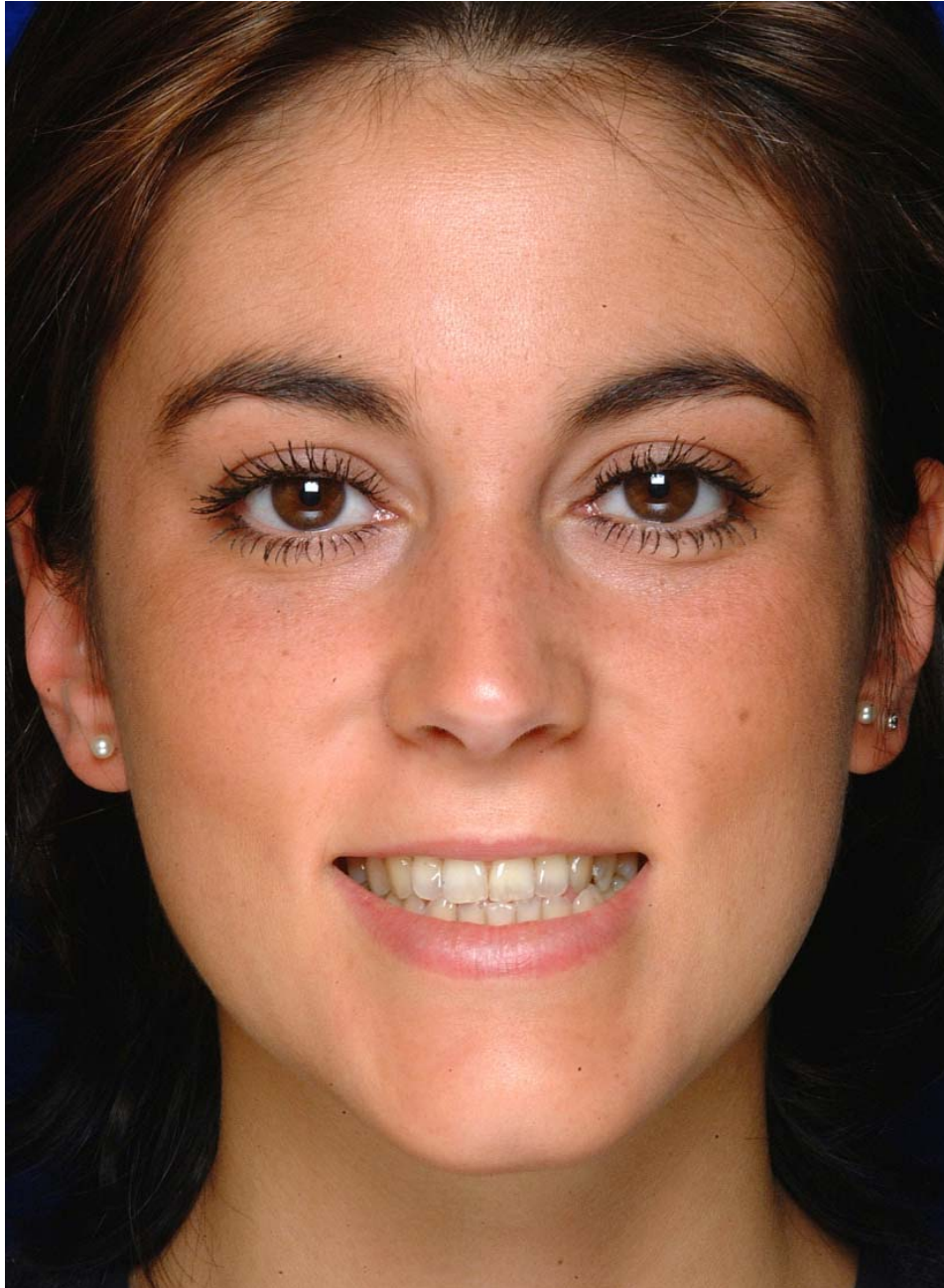

Clinical case n° 6
Fig. 6-02 frontal while smiling



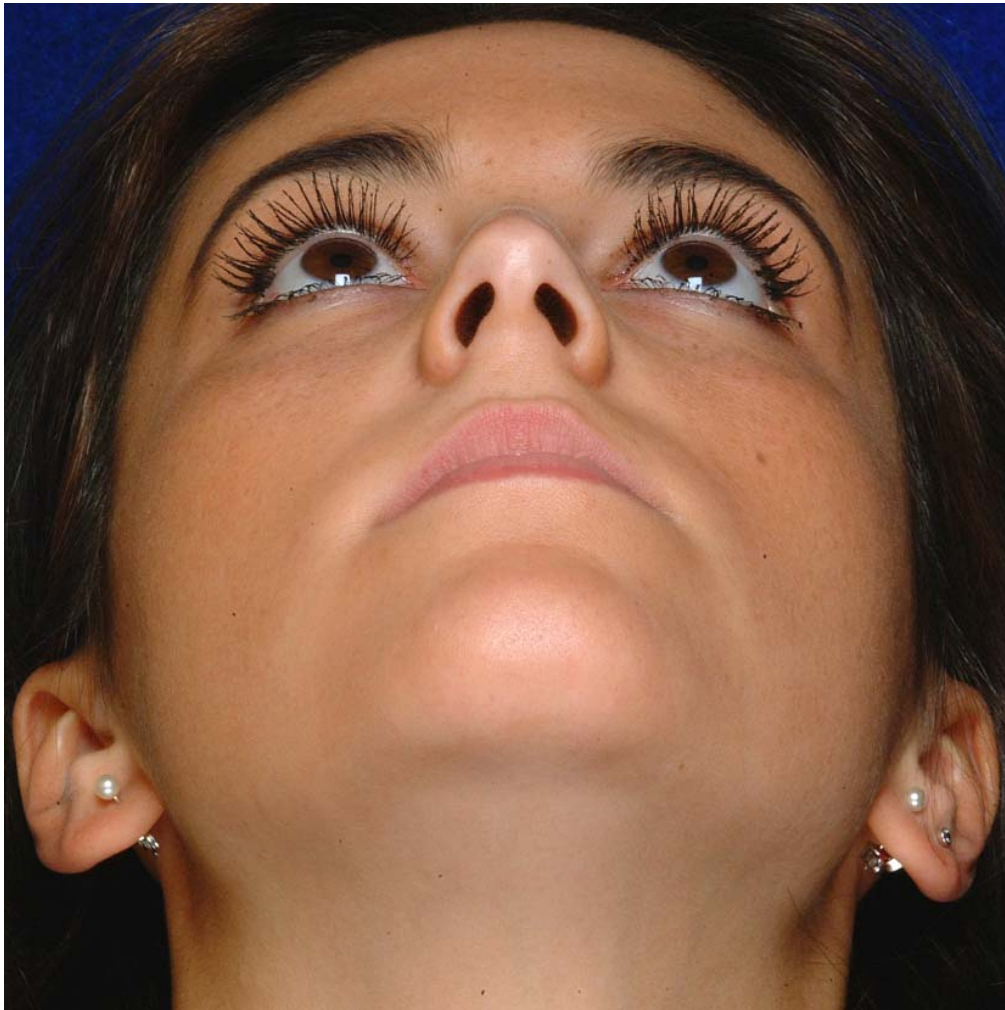

Clinical case n° 6
Fig. 6-03 basal view



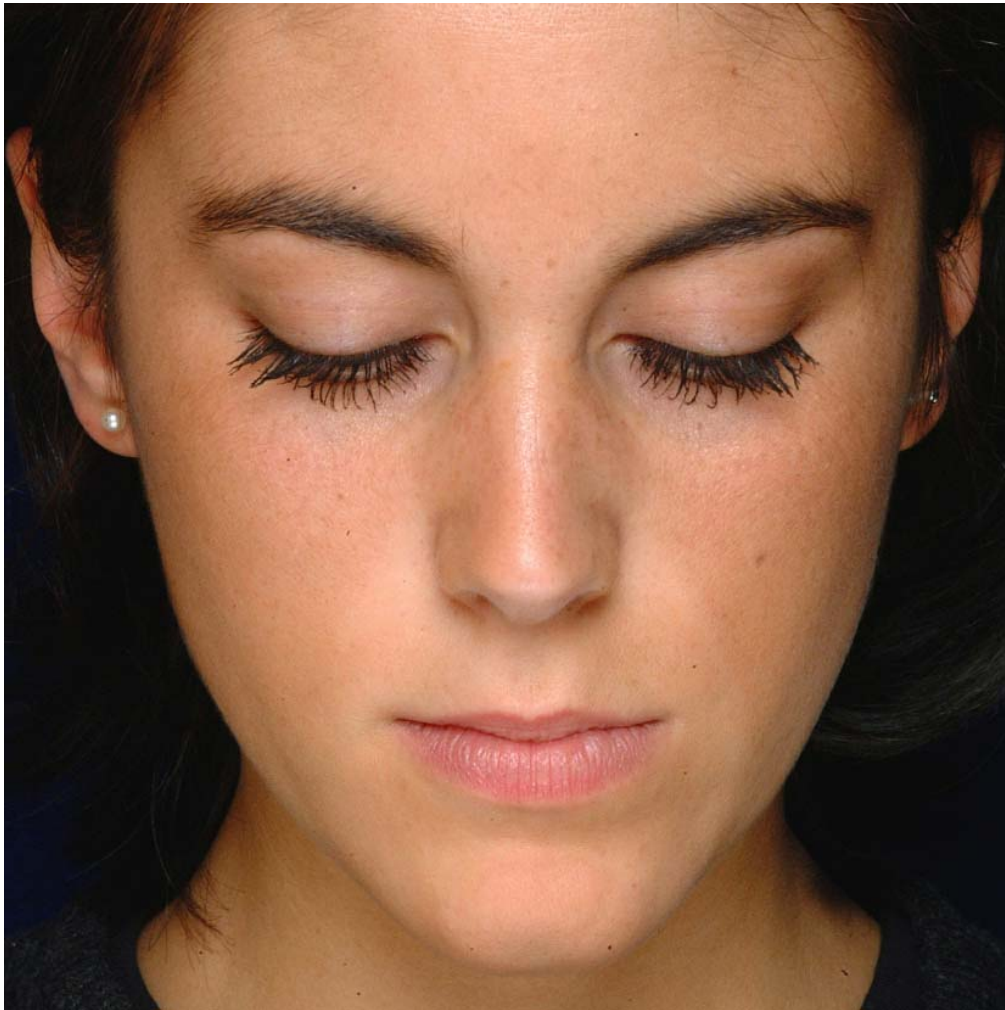

Clinical case n° 6
Fig. 6-04 face down view



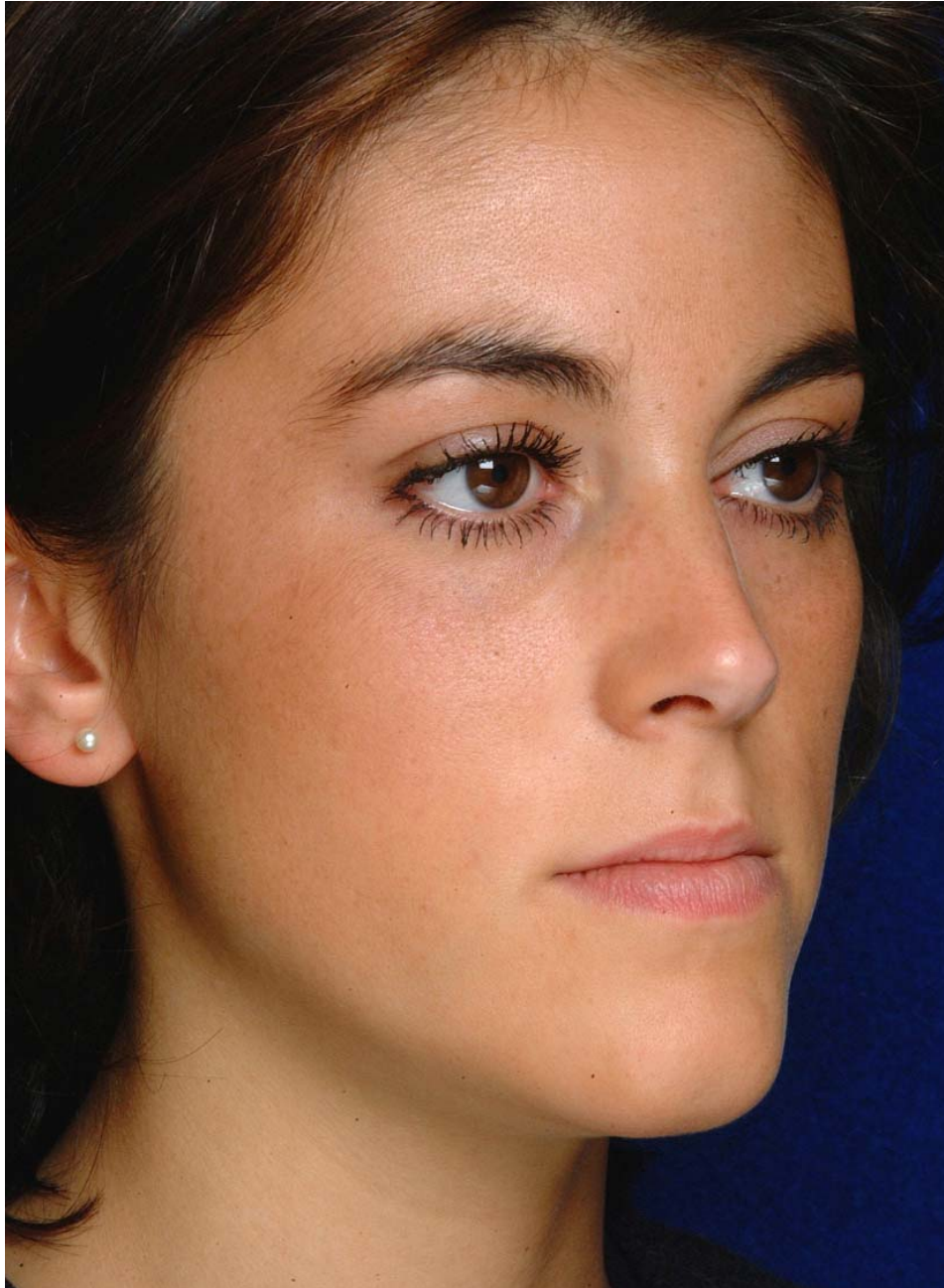

Clinical case n° 6
Fig. 6-05 oblique right view



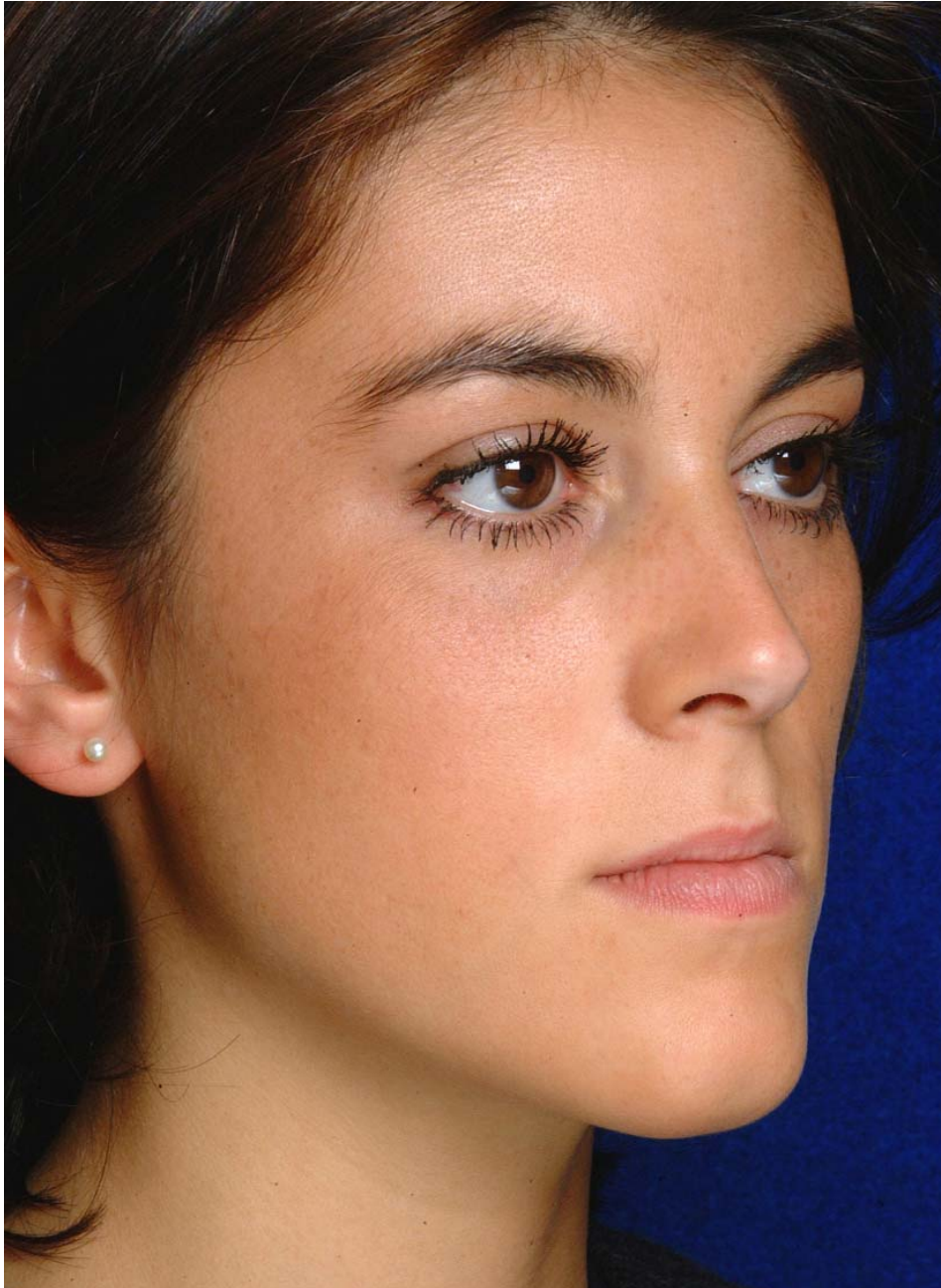

Clinical case n° 6
Fig. 6-06 frontal view



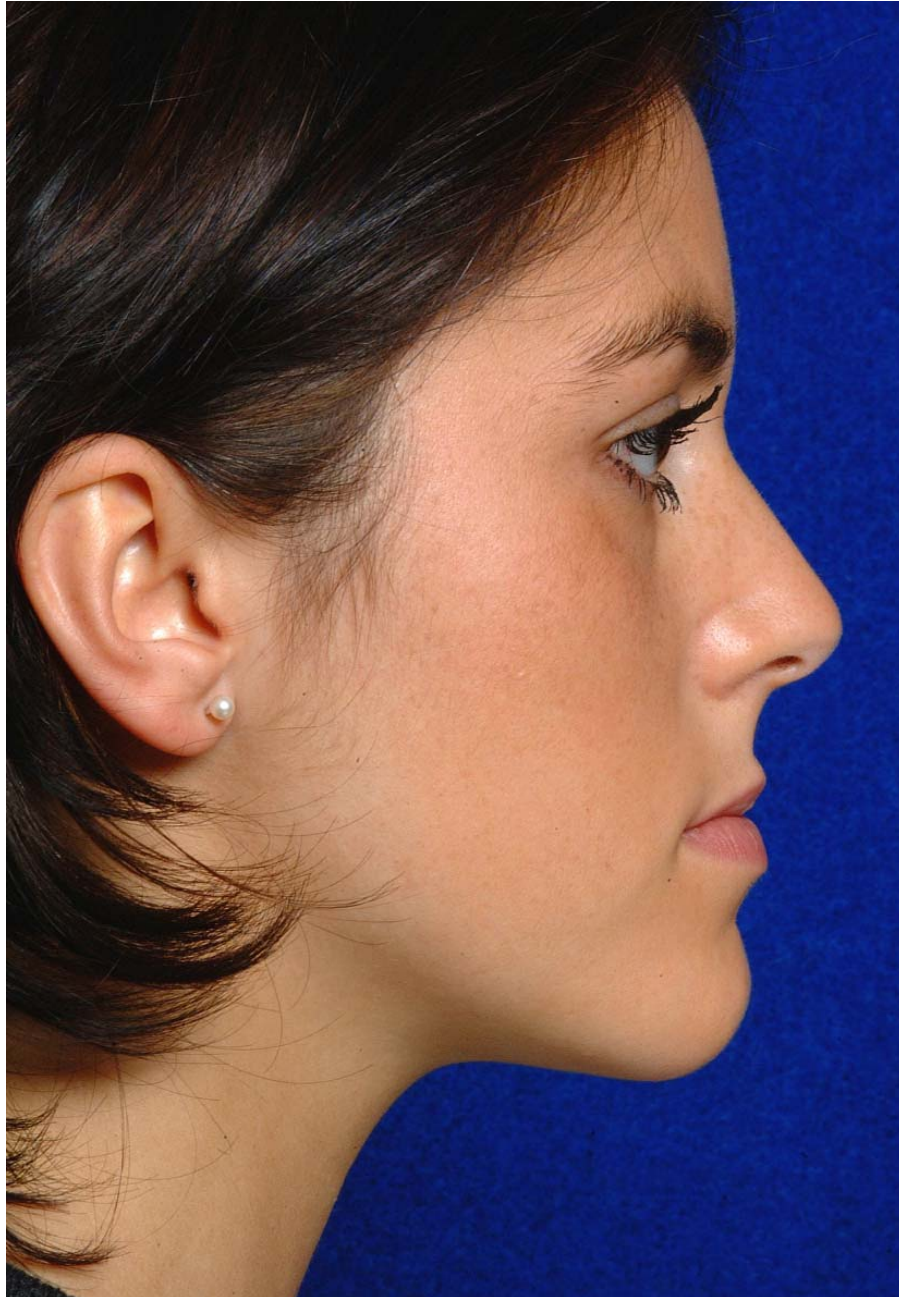

Clinical case n° 6
Fig. 6-07 profile right view



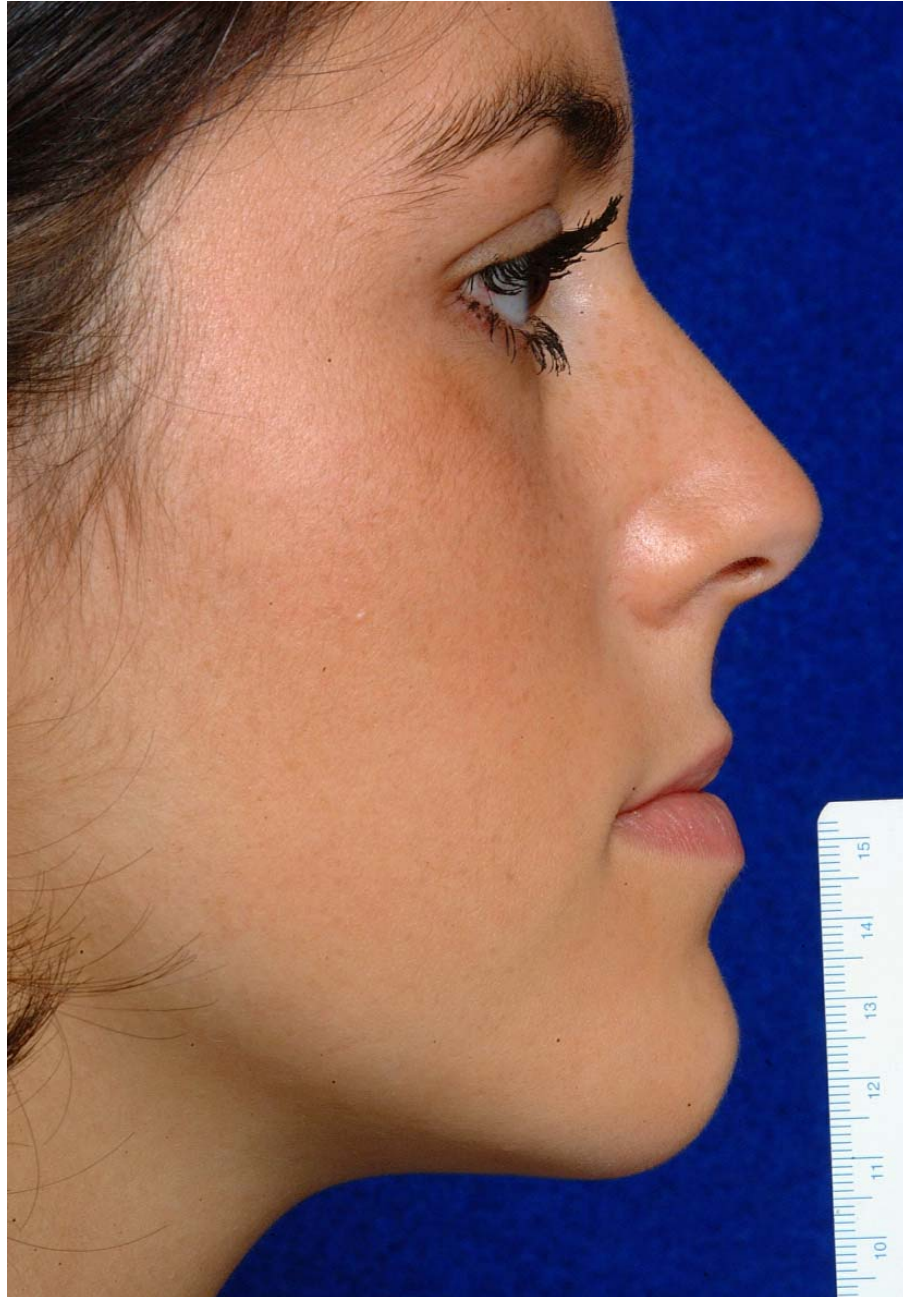

Clinical case n° 6
Fig. 6-08 profile with ruler



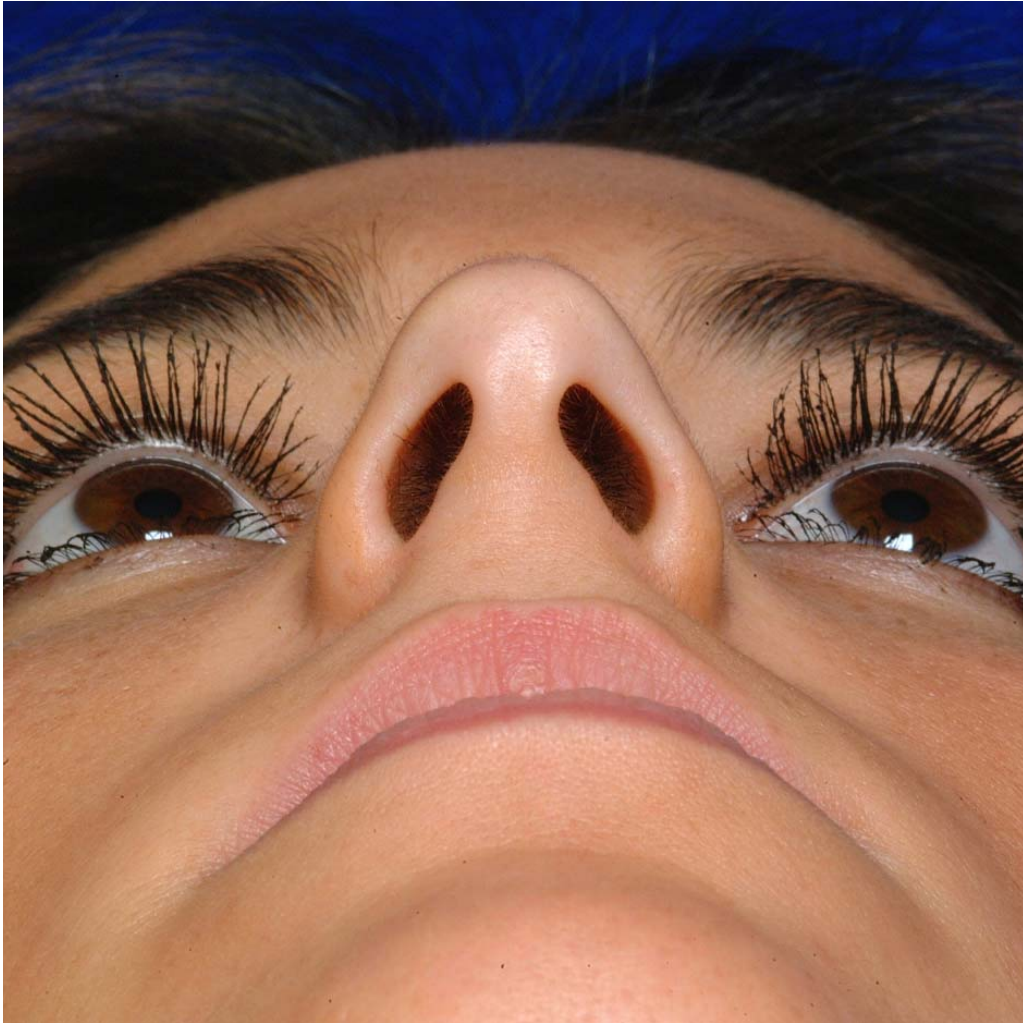

Clinical case n° 6
Fig. 6-09 nasal base view



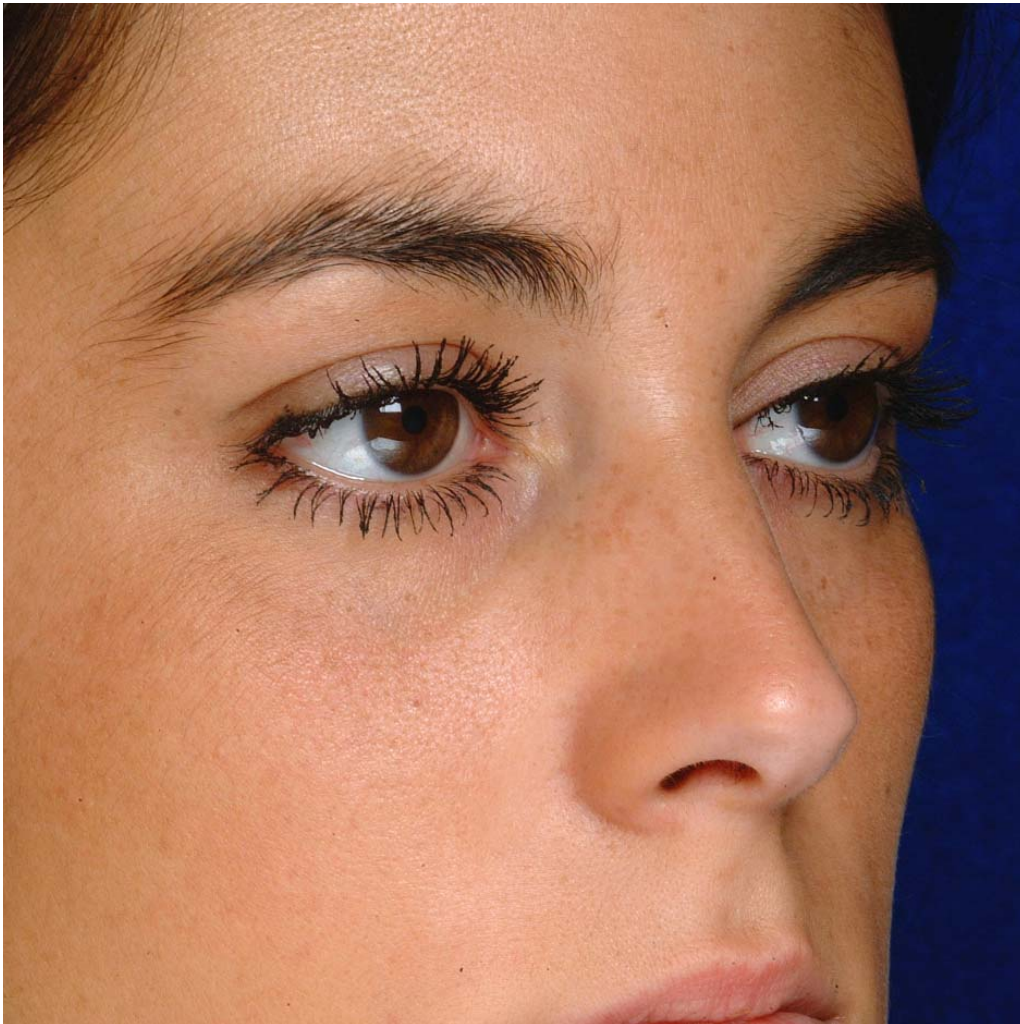

Clinical case n° 6
Fig. 6-10 eye oblique right view



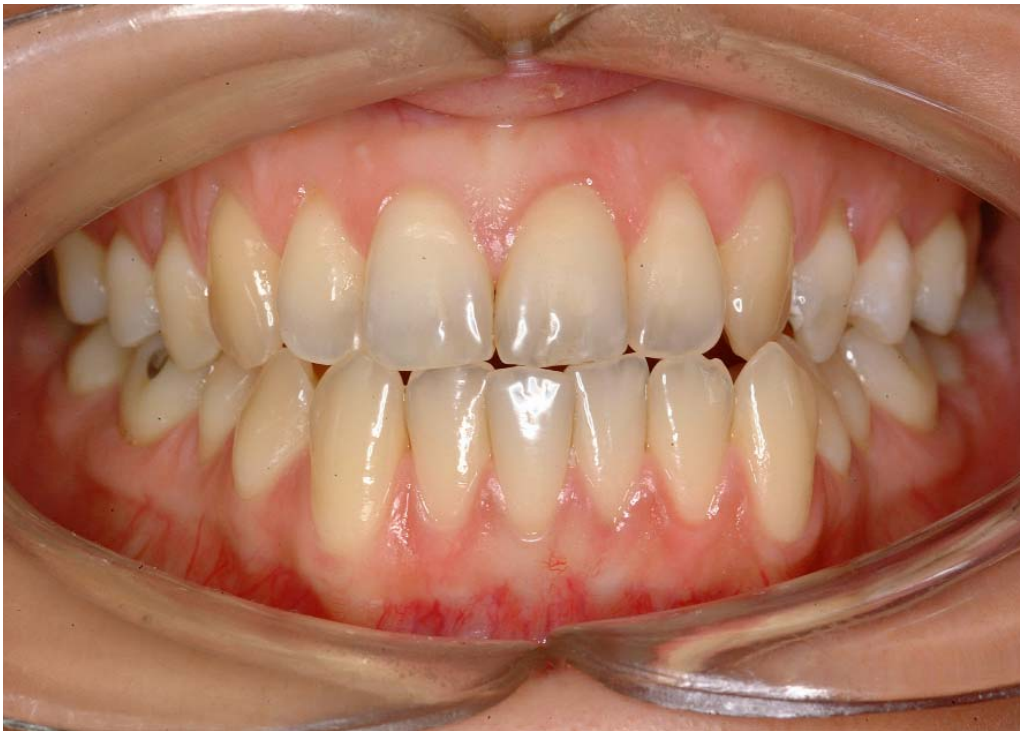

Clinical case n° 6
Fig. 6-11 intraoral



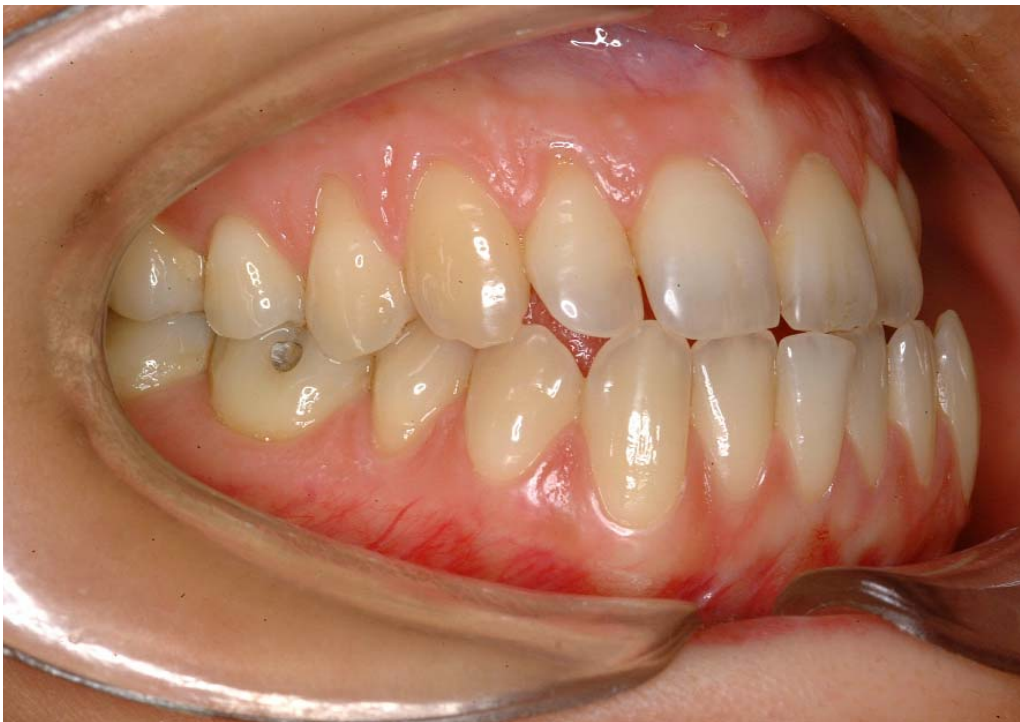

Clinical case n° 6
Fig. 6-12 intraoral